

Primary Small Cell Neuroendocrine Carcinoma of Bladder – A Rare Diagnostic Entity

Prachi^{1*}, Gaurav Sharma²

¹Senior Resident, Dharamshila Narayana Superspeciality Hospital, New Delhi, India

²Senior Consultant, Dharamshila Narayana Superspeciality Hospital, New Delhi, India

*Correspondence should be addressed to Prachi; prachipath123@gmail.com

Received date: May 25, 2021, **Accepted date:** June 15, 2021

Copyright: © 2021 Prachi, et al. This is an open-access article distributed under the terms of the Creative Commons Attribution License, which permits unrestricted use, distribution, and reproduction in any medium, provided the original author and source are credited.

Abstract

Primary small cell carcinoma of the bladder is very rare pathological entity, follows an aggressive course and carries poor prognosis. The literature carrying these articles are scarce and due to which it poses a diagnostic challenge to the radiologist and urologists. Herein, we present a case of small cell carcinoma of urinary bladder in a 75-year-old male patient initially reported as poorly differentiated urothelial carcinoma on transurethral resection of bladder tumor specimen to emphasize its rarity as well as the role of immunohistochemistry to differentiate between the two.

Keywords: Small cell carcinoma, Bladder, Immunohistochemistry

Primary small cell neuroendocrine carcinoma of the urinary bladder is a rare histological type shows poor differentiation and behaves in a highly aggressive manner. It accounts to 0.3- 0.7% of all bladder tumors [1,2]. Neuroendocrine carcinomas predominantly occur in respiratory and gastrointestinal tract and very rarely in the urinary bladder.

Due to rarity of the tumor, its pathogenesis is unknown. Urothelial cell origin, stem cell theory and malignant transformation of neuroendocrine cell of urinary bladder lay the hypothesis of its pathogenesis [1].

We hereby report a case of small cell carcinoma of urinary bladder in a 75-year-old male patient initially reported as poorly differentiated urothelial carcinoma on transurethral resection of bladder tumor specimen to emphasize its rarity as well as the role of immunohistochemistry to differentiate between the two.

Case History

A 75-year-old male patient presented with gross haematuria and pelvic pain since a month. He is a chronic smoker with 40-pack year index. His family history is

insignificant. Ultrasonography showed 2 × 2 cm broad based solid heteroechoic mass along the left lateral wall of urinary bladder.

His urine examination revealed presence of occult blood with microscopic examination of 3-4 RBC/ HPF. Other laboratory parameters were within normal limits. Following which he underwent transurethral resection of the bladder tumour. Grossly, we received multiple grey white to grey brown soft tissue pieces measuring 2 × 1.5 × 1.0 cm. entirely processed in one block. On pathological examination with haematoxylin and eosin staining demonstrated sheets and nests of loosely cohesive small round to oval cells with hyperchromatic coarsely granular nuclear chromatin and scanty cytoplasm invading lamina propria without muscle invasion. Occasional mitotic activity is seen and was reported as High grade poorly differentiated carcinoma with small cell features (Figures 1A and 1B). Additional pathological findings were marked chronic cystitis with cystitis et glandularis with urothelial carcinoma *in situ* features. On immunohistochemistry panel, the tumour cells were immunoreactive for CK7 (Figure 1C), CD56 (Figure 1D), synaptophysin (Figure 1E) Chromogranin and Ki67 (Figure 1F) and non-immunoreactive for CK20, HMWCK, uroplakin and

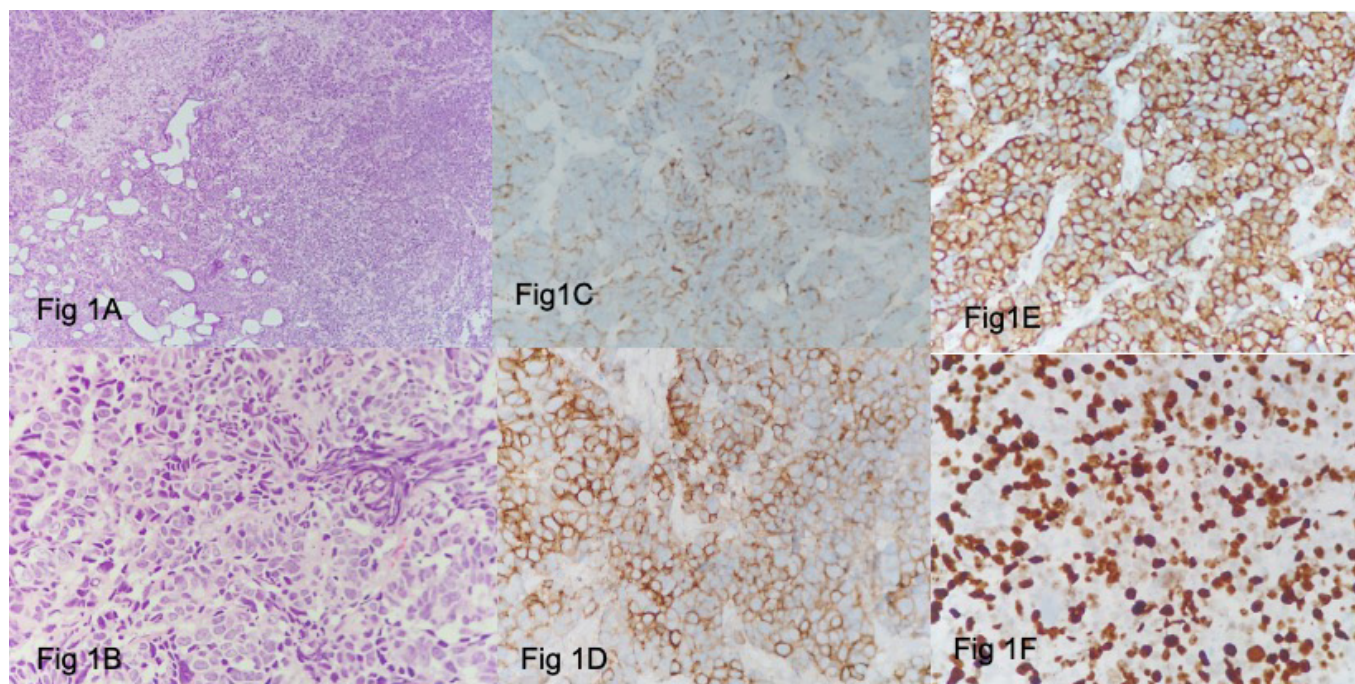

Figure 1: A and B- Microphotograph showing sheets and nests of loosely cohesive small round to oval cells with hyperchromatic coarsely granular nuclear chromatin and scanty cytoplasm [H and E staining]. **C-** Immunoreactive score 2+ in tumour cells [IHC stain CK7, X400]. **D-** Immunoreactive score 3+ in tumour cells [IHC stain, CD56 X400]. **E-** Immunoreactive score 4+ in tumour cells [IHC stain, Synaptophysin X400]. **F-** Immunoreactive 80% in tumour cells [IHC stain, Ki-67 X400].

GATA-3. Morphologic and immunohistochemistry features were consistent with small cell neuroendocrine carcinoma with >95% of neuroendocrine component. The patient was planned for radical cystectomy, for which he refused after being informed on the associated morbidity risk and eventually succumbed to the disease 2 months after the diagnosis.

Discussion

Neuroendocrine carcinoma presumably arises from the epithelium lined organs like respiratory tract and gastrointestinal organs, urinary bladder being the rarest site of it.

Most common symptom of presentation is haematuria in 88% of cases. Other symptoms include local irritation, pelvic pain and urinary obstruction. These patients rarely have distant metastasis or paraneoplastic syndrome [3].

Usually, small cell carcinoma of the urinary bladder is admixed with the urothelial carcinoma in 68% of the cases, but in our present case there was no evidence of urothelial carcinoma and it was purely small cell neuroendocrine carcinoma.

On histology carcinoma of lung also resembles small cell carcinoma of urinary bladder, many a times. Hence immunohistochemistry aids in distinguishing them from various other differential diagnosis like high- grade urothelial carcinoma, lymphoma, carcinoid and lympho-epithelial like carcinoma from lung [4].

The IHC markers used are Chromogranin, Synaptophysin, CD56, and NSE for neuroendocrine tumours.

The typical microscopic features are hypercellularity, necrosis, nuclear chromatin crush artefact and mitoses. The present case had typical microscopic and immunohistochemical features appreciated on Transurethral resection of bladder tumour. Thus, a definitive diagnosis was rendered considering both the microscopic as well as immunohistochemical features [3].

The mainstay of management of Neuroendocrine carcinoma is not well- defined. Therapeutic modalities may vary and it includes transurethral resection, cystectomy, radiation therapy and systemic chemotherapy. If the tumour is limited to the bladder, then surgical resection alone is likely and in combination with adjuvant or neoadjuvant chemotherapy is beneficial [5].

Conclusion

As the etiology and natural history of small cell carcinoma of the urinary bladder is not well-known, hence its challenging to both the pathologist and urologists for its diagnosis and treatment. Its diagnosed presumably by histopathological and immunohistochemical characteristics. Multimodal approach to treatment is recommended and carries poor prognosis. Long term up follow-up is warranted as there are chances of recurrences and distant metastasis.

References

1. Cheng L, Jones TD, McCarthy RP, Eble JN, Wang M, MacLennan GT, et al. Molecular genetic evidence for a common clonal origin of urinary bladder small cell carcinoma and coexisting urothelial carcinoma. The American Journal of Pathology. 2005 May 1;166(5):1533-9.
2. Trias I, Algaba F, Condom E, Español I, Segui J, Orsola I, et al. small cell carcinoma of the urinary bladder. European Urology. 2001;39(1):85-90.
3. Church DN, Bahl A. Clinical review—small cell carcinoma of the bladder. Cancer Treatment Reviews. 2006 Dec 1;32(8):588-93.
4. Epstein JI, Amin MB, Reuter VE. Bladder biopsy interpretation. Lippincott Williams and Wilkins: Philadelphia; 2004. p. 126-8.
5. Naturale RT, MacLennan GT. Small cell carcinoma of the bladder. The Journal of Urology. 2006 Aug 1;176(2):781.